

An Overview about Colorectal Endoscopic Submucosal Dissection

Ahmed Mahmoud Mohamed Mahmoud¹, Ihab Barsoum Fahim¹, Waseem Mohamed Seleem¹, Hayam Elsayed Hassan Rashed², Kareem Essam Eldin Hadad³

1 Department of Internal Medicine, Faculty of Medicine, Zagazig University, Egypt

2 Department of Pathology, Faculty of Medicine, Zagazig University, Egypt

3 Department of Internal Medicine, Faculty of Medicine, Cairo University, Egypt

Corresponding author: Ahmed Mahmoud Mohamed Mahmoud

Email: AhmadmahmoudIMM2@gmail.com, AMMahmoud@medicine.zu.edu.eg

Article History

Volume 6, Issue 2, April 2024 Received:3June2024 Accepted: 11 July 2024 Published: 11 July 2024 doi: 10.48047/AFJBS.6.2.2024.1618-1632 Abstract:Background:A less invasive alternative to surgical resection, endoscopic submucosal dissection (ESD) allows for the en-bloc removal of malignant colorectal lesions. Important steps in patient selection include lesion categorization, architectural detection, and depth of invasion estimate. Paris, lateral spreading tumor (LST), narrow band imaging (NBI), international colorectal endoscopic (NICE), and Japanese NBI expert team (JNET) are just a few of the categorization methods that experienced endoscopists have incorporated into their daily practice to improve the accuracy of lesion detection. In cases of big, depressed, and protruding colonic lesions with shallow submucosal invasion, major medical organizations advise using endoscopic shunt drainage (ESD) instead of granular filtration (NG). As the depth, tumor location, and tumor size all rise, the likelihood of submucosal invasion increases. Because of its better curative resection rate and lower recurrence rate, endoscopic submucosal resection (ESD) is the method of choice for managing bigger colonic lesions compared to endoscopic mucosal resection (EMR). As much as 11% and 16% of patients, respectively, may experience serious consequences such bleeding and perforation. Problems with insurance coverage, a shortage of skilled clinicians, and individual patient factors including obesity and a high percentage of previously treated lesions make ESD difficult to conduct in developed nations.

Keywords:Colorectal Endoscopic Submucosal Dissection.

Introduction

Endoscopic mucosal resection (EMR) and endoscopic submucosal dissection (ESD) are two methods for the removal of pre-malignant and early malignant colonic lesions. EMR is usually not successful for en-bloc removal of lesions greater than 20 mm in diameter; piecemeal resection of larger lesions has been shown to correlate with a higher recurrence rate in comparison to ESD.<u>1</u> Conventional EMRs usually result in endoscopic piecemeal mucosal resection of large lateral spreading tumors \geq 20 mm, with reports of local recurrence rates ranging from 7.4 to 17%.<u>2</u>

The concept of ESD was first introduced in the late 1990s for en-bloc removal of superficial gastric malignancies in Japan.² Considering the greater recurrence rate of larger lesions after EMR, ESD is preferred for lesions with limited submucosal invasion and particularly if the lesions are larger than 30 mm.³ ESD allows for exact histopathological evaluation of the specimen margin, enhancing its utility and avoiding further unnecessary surgical interventions.

Indications of ESD for Colonic Lesions

The adoption of ESD worldwide for the treatment of early-stage colorectal cancers promoted various societies and gastrointestinal associations to publish guidelines and recommendations to standardize the practice. One of the first updated guidelines was released by the Japanese Gastroenterological Endoscopy Society (JGES) in 2015. According to the JGES, indications for ESD include:<u>4</u>

- En-bloc resection is not feasible with EMR
- LST-NG, particularly LST-NG (PD)
- Kudo VI-type pit pattern
- Shallow SM invasion
- Large depressed-type tumors
- Large protruded-type lesions
- Mucosal tumors with submucosal fibrosis
- Sporadic localized tumors in conditions of chronic inflammation such as ulcerative colitis
- Local residual or recurrent early carcinomas after endoscopic resection

The European Society of Gastrointestinal Endoscopy (ESGE) also released their recommendations on the same year, focusing on ESD application in Western populations. Their recommendations were similar to the JGES guideline, advising ESD for colorectal lesions with depressed morphology and irregular or nongranular surface pattern, particularly if the lesions are larger than 20 mm³. The guideline still referred to surgery for gold standard treatment for lesions IIa + c, IIc, III, non-lifting lesions, or LST-NG > 20mm, with the exception of rectal lesions, however.<u>3</u>

Most recently, the American Gastroenterology Association (AGA) clinical practice update was released in 2019, recommending ESD for colonic lesions with Kudo V-type pit pattern, depressed component (Paris 0–IIc), complex morphology (0–Is or 0–IIa+Is), rectosigmoid location, nongranular LST (adenomas) 20 mm in size, granular LST (adenomas) > or =30 mm in size, and residual or recurrent colorectal adenomas. <u>5</u> For lesions with unfavorable features after resection, further surgical intervention might be necessary.

The most recently published Korean practice guideline, 2020, similar to the Japanese clinical guideline in 2015, acknowledged that the presence of poor histopathological types (poorly differentiated adenocarcinoma, signet ring cell carcinoma, mucinous carcinoma, deep mucosal invasion, lymphovascular invasion, and intermediate-to-high grade tumor budding requires further surgical intervention after endoscopic resection considering the higher recurrence rate in lymph nodes).<u>6</u>

Evaluation Before ESD

It is highly important to visually differentiate adenoma from adenocarcinoma based on surface and microvessel patterns, and color uptake using dye-assisted colonoscopy (ea. indigo carmine) or image-enhanced technology (such as narrow band imaging [NBI], i-scan or blue laser imaging [BLI]).

Endoscopic prediction of invasive carcinoma is challenging. Multiple studies proposed a variety of inspection techniques which facilitate endoscopic morphological detection of advanced dysplastic lesions. The first and most commonly used system is the "Paris classification".

According to the Paris classification, colonic neoplastic lesions stratify into polypoid (pedunculated 0-Ip, sessile 0-Is and semi-pedunculated 0-Isp), non-polypoid (elevated 0-IIa, flat 0-IIb, depressed 0-IIc), and excavated or ulcerated lesions (0-III).7 IIc and 0-III are depressions less than 1.2 mm and greater 1.2 mm, respectively<u>8</u> Utilizing the Paris classification in common practice provides an estimation for depth of invasion. According to the original Paris workshop, of the 3680 colonic lesions, the proportion of invasion

into the submucosa was 5% for 0-Ip, 34% for 0-Is, 4% for 0-IIa, 0% for 0-IIb, and 61% for 0-IIc lesions.<u>7</u> In a study of 479 patients, 0-Is lesions had low malignant potential (7.5%), whereas 0-IIc or IIa+c adenomas carried a 31.8% risk of cancer and submucosal invasion.<u>9</u>

Another method of classifying colonic protruded lesions is based on their lateral expansion behavior without a significant increase in height. Lesions with elevation above the mucosa and larger than 10 mm in size are called lateral spreading tumors; granular (LST-G) types are classified as homogeneous (LST-G-H) [Paris IIa] and nodular mixed (LST-G-NM) [Paris IIs +Is] whereas lateral spreading non-granular tumors (LST-NG) are classified as type pseudo-depressed (LST-NG- PD) [Paris IIa+ IIc] and flat elevated type (LST-NG-FE) [Paris IIa]. Various studies have focused on submucosal invasion of these different subtypes. 7 Uraoka et al evaluated histopathological difference in 511 colorectal lateral spreading tumors and found that LST-NG type had a 14% risk of submucosal invasion in comparison to 7% risk in LST-G types. 10 The authors also found that certain features were associated with higher risk of submucosal invasion, such as the presence of a large nodule (≥ 10 mm) in LST-G type and larger tumor size (≥ 20 mm) in LST-NG type.<u>10</u> Similar results were shown by Moss et al in a multicenter prospective trial of 479 colonic lesions resected by EMR in which the risk of submucosal invasion was higher in LST-NG than LST-G tumors (15.3% vs 3.2%).9 Xu et al focused on pathological difference amongst 137 LST colonic lesions removed by ESD based on their subtypes. The authors showed that, of LST-G tumors, mixed nodular LST-G tumors had higher prevalence of high-grade intraepithelial neoplasia (43.9%) compared with homogenous LST-G tumors (7.1%).11 Xu et al did not note any statistical difference in the presence of high-grade dysplasia between LST-NG-PD and LST-NG-FE.11 Most recently, Bogie et al performed a meta-analysis of 2949 studies and found that the risk of submucosal invasion amongst LST-NG-PD, LST-G-NM, LST-NG-FE and LST-G-H were 31.6%, 10.5%, 4.9% and 0.5%, respectively.12

Magnified endoscopy and virtual chromoendoscopy such as narrow band imaging (NBI) are commonly used by advanced endoscopists to better characterize colonic lesions and their architecture. One system that is commonly used to distinguish colonic neoplastic lesions via magnifying endoscopy and chromoendoscopy is "Kudo pit-pattern classification." In kudo pit pattern system, type I and II pit patterns predict non-neoplastic lesions, types III and IV are most likely low-grade neoplasia (tubular adenoma), and type V is at high risk for harboring invasive carcinoma.<u>13</u> A meta-analysis of 20 studies including 5111 colorectal lesions evaluated the diagnostic accuracy of Kudo's pit pattern. The pooled sensitivity and specificity of Kudo's pit pattern for differentiation of neoplastic and non-neoplastic polyps was 89% and 85.7%, respectively,<u>14</u> making it an accurate diagnostic method for colonic neoplasm differentiation.

There are currently two NBI classifications: NBI international colorectal endoscopic (NICE) classification and Japanese NBI expert team (JNET) classification. Both systems focus on assessing surface pattern, vascular markings ± color of the lesion for differentiating neoplastic and non-neoplastic lesions. According to the NICE classification, colonic lesions are divided into 3 types: type 3 with dark to brown background, disrupted or missing vessels and irregular surface pattern most likely to contain deeper submucosal invasion15 Type 2 with adenomatous lesions to superficial submucosal invasive neoplasm, presenting with browner color with brown vessels surrounding white structures. Type 1 lesions are usually hyperplastic, have similar color to the surrounding mucosa, may have lacy vascular pattern or lack any specific vascular pattern. 15 The accuracy of each NICE classification criteria by inexperienced participants before and after training for predicting submucosal invasion was described by Hayashi et al in 2013.15 The study was remarkable for vessel markings yielding the highest sensitivity (88%) and surface pattern providing the highest specificity (88.9%) in submucosal invasion estimation.15 One of the main limitations explained by experts utilizing the NICE classification is the difficulty differentiating high-grade dysplasia and superficial mucosal invasion from lowgrade dysplastic lesions. To overcome the above-mentioned limitation, the JNET classification was proposed in 2014.16 The JNET classification consists of four categories: 1, 2A, 2B and 3.16 In comparison to the NICE classification, in the JNET system lesions are classified based on the vessel and surface pattern only.<u>16</u> Histopathologically, hyperplastic polyp/sessile serrated polyp (SSP), low-grade intramucosal neoplasia, high-grade intramucosal neoplasia, and deep submucosal invasive cancer were seen in 1, 2A, 2B, and 3 types, respectively.<u>16</u> Differentiating type 2b (variable caliber of vessels, irregular distribution of vessels, and irregular or obscure surface pattern) and type 3 (loose vessel area, interruption of thick vessel, and amorphous areas of surface pattern) could be challenging even for experienced endoscopists. The sensitivity of the JNET classification for type 2b lesions is 44.9% to 53.8% in the published literature.<u>17.18</u> Other methods of light amplification for enhancing tumor characterization have been proposed over the

years, such as blue laser imaging (BLI) and linked color imaging (LCI). Diagnostic accuracy for differentiating neoplastic and non-neoplastic lesions using LBI was previously reported at 98.4%.19 LCI has been shown to improve the adenoma detection rate in various studies.20,21 Although NBI is a useful tool in differentiating between neoplastic and non-neoplastic lesions, NBI images are darker in comparison to the white-light images. I-scan, which uses image-enhanced technology, provides detailed views of mucosal surface structures within the gastrointestinal tract;22 although, according to a recent study of 66 patients with large colonic polyps (size >10 mm but <50 mm), NBI and i-scan had overall similar diagnostic accuracy: 73.7% and 75.8% in NBI and i-scan groups, respectively.23

Although utilizing most of these systems increases predictions of dysplastic potency and tumor aggressive behavior, the diagnostic accuracy rate of discriminating neoplastic from non-neoplastic lesions was reported to be approximately 80% for standard observation, 96–98% for pit pattern observation, and 95% for magnifying observation using NBI and BLI.<u>4</u>

Histological Classification

Depth of invasion into submucosa and deeper colonic layers based on pathological assessment have been described according to different classification methods such as TNM staging, Haggitt and Kikuchi systems. According to "TNM staging" of colon rectal cancer, T1 means the malignant cells invade through the muscularis mucosae into the submucosa, but do not breach the muscularis propria. If adenocarcinoma is limited to the mucosa it is called "carcinoma in situ (Tis)" or "intramucosal adenocarcinoma".24 Although the TNM system is used for staging of malignant colorectal lesions post resection, the "Haggitt system" provides better definition for resection purposes in pedunculated lesions.25 Haggitt level 1 describes carcinoma invasion into the submucosa limited to the head of the polyp. In level 2, invasion extends into the neck of the polyp. Level 3 includes carcinoma invasion of the stalk of the polyp, and level 4 describes invasion below the stalk but still limited to the submucosa with no extension into the muscularis propria.25 The more advanced the Haggitt level, the higher chance of deeper tumoral invasion.

"Kikuchi classification" is used to predict depth of invasion into the submucosa of the malignant lesion; SM1 means invasion into the upper 1/3 of submucosa, SM2 means invasion into upper 2/3 of submucosa, and SM3 means invasion into the lower 1/3 of the submucosa.<u>26</u>

Endoscopic Ultrasound (EUS) Before ESD

Besides endoscopic morphological features, which are a great tool in predicting malignant potential of the lesion, multiple studies have focused on the utility of EUS for staging in colorectal lesions. Over the years, the reported sensitivity of EUS for proper staging of early-stage colorectal cancer has been 57-91%. One of the original meta-analyses in 2009 included 42 studies (n = 5039) and reported 87.8% pooled sensitivity and 98.3% pooled specificity for detection of rectal T1 lesions via EUS.<u>27</u>

Subsequently, a prospective study of 494 patients with rectal cancer investigated a United Kingdom registry in 2012, and found that, compared with histology, EUS had a sensitivity and specificity for staging a T1 cancer accurately in 57.1% and 73%, respectively.<u>28</u> In 42.9% of cases, the T1 stage was inaccurately scored by EUS, including 24.2% understaged as benign and 18.7% overstaged as malignant.<u>28</u>

In a study published by Kongkam et al in 2014, a forward viewing radial EUS was utilized in the evaluation of 21 patients with colon cancer; the overall accuracy rates for the T and N staging of colon cancer were 81.0% and 52.4%, respectively.29 Most recently, a 2016 meta-analysis by Gall et al including 10 studies focusing on the utility of mini-probe EUS for staging colorectal cancer, showed that the pooled sensitivity and specificity for staging were 91% and 98% for T1 tumor.30 Although the utility of 12 MHz EUS mini-probes are not

globally nor widely available, accuracy of diagnoses of T and N stages were 88% and 82%, respectively, regardless of the location or extension of the tumor.<u>31</u>

Lymph Node Metastasis and Submucosal Invasion

Endoscopic resection is only safe in the absence of lymph node (LN) metastasis. Early colorectal carcinomas are divided into intramucosal carcinomas (Tis) and submucosal carcinomas (T1). Multiple studies and review papers analyzed predictive factors for LN metastasis in early stages of colorectal neoplasm. LN metastasis occurs in 6.8–17.8% of T1 lesions.<u>32</u> Based on one of the earliest studies in this field, LN metastasis in T1 carcinoma of the colon and rectum, the rates of LN metastasis for tumors invading the upper (SM1), middle (SM2), and lower (SM3) thirds of the SM, were 2%, 9%, and 35%, respectively.<u>33</u>

The odds ratio of LN metastasis increases to 3.0–3.87 with depth of submucosal invasion ≥1000 µm.<u>34,35</u> One of the original landmark Japanese studies showed no risk of LN metastasis with submucosal invasion depth <3000 μm in pedunculated lesions and <1000 μm in non-pedunculated lesions.<u>36</u> However, the association between depth of invasion and LN metastasis is not as clear as expected, and depth of invasion has low predictive value for LN metastasis. For example, in a study of 473 patients with early colorectal cancer in China from 2007 to 2018, larger tumor size and the presence of lymphovascular invasion were associated with higher risk of LN metastasis;37 no difference in LN metastasis was observed based on depth of invasion. <u>37</u> All guidelines in the last 5 years refer to >1000 μ m as an unfavorable risk factor for LN metastasis. Despite the general acceptability of 1000 µm as the predictive cut off, the depth of invasion associated with LN metastasis varied in the literature. Lee at al, in a multivariate analysis of 263 submucosal invasive colorectal carcinomas, found that tumor sprouting (OR 8.83; 3.04-25.69), submucosal invasion depth >2000 µm (OR 3.68; 1.19–11.37), and lymphatic invasion (OR 3.48; 1.19–10.13) are risk factors for LN metastasis.38 All LN metastasis with SM depth <2000 µm showed tumor sprouting without lymphatic invasion.38 In a recent study by Han et al, 492 patients with biopsy-proven submucosal invasive colorectal carcinoma who underwent curative surgery between 2008 and 2012 were included. Independent predictive factors for LN metastasis included depth of submucosal invasion >1900 μ m (OR 7.5; 3.1–18.3; p <0.001), venous invasion (OR 2.4; 95% CI 1.1–5.5; p = 0.03), and poorly differentiated/mucinous adenocarcinoma (OR 6.3; 95% CI 1.3-30.8; p = 0.02).39

As mentioned earlier, the risk of LN metastasis increases in proportion to the depth of submucosal invasion as determined by Haggitt and Kudo classification methods. For example, Haggitt level 4 and Kudo SM2-3 have the highest risk of LN metastasis.<u>6</u> Sessile polyps >20 mm in size, with Paris 0-IIa + IIc or non-granular surface, or Kudo V-type pit pattern were reported to harbor submucosal invasion in 15–56% of polyps.<u>9</u> Wallace et al and similarly Bosch et al meta-analyses reported invasion into SM3, submucosal invasion \geq 1 mm, presence of lymphovascular invasion, location in the lower third of the rectum, poor differentiation, tumor budding, and incomplete polypectomy as independent risk factors associated with an increased risk of LN metastasis, which may warrant surgical radical resection.<u>40,41</u>

Morphological appearance of the tumor is also highly important in its risk of metastasis to the LNs. In an analysis of 693 patients in Italy from 2016 to 2019 with granular mixed laterally spreading colorectal tumors, the risk of submucosal invasion was 10%; independent risk factors for increased risk of submucosal invasion were tumor size \geq 4 cm and rectal location.42

Location of the tumor has also been linked to higher potential for LN metastasis. T1 colorectal cancers have a progressively higher risk of LN metastasis as their location becomes more distal.<u>43</u> In 2004, Okabe et al prospectively analyzed 428 resection colonic neoplastic lesions and found that overall LN metastasis was 10% and more commonly seen in the rectum in comparison to the left colon (15% vs 8%) or right colon (15% vs 3%).<u>43</u> Independent risk factors for LN metastasis in the Okabe trial were depth of invasion and lymphovascular invasion.<u>43</u>

In the absence of any unfavorable risk factors for LN metastasis, Nakadoi et al reported a 1.2% risk of lymph node metastasis regardless of the submucosal invasion depth. <u>44</u> Similarly, Yoshii et al observed 1.9% of

lymph node metastasis in the absence of unfavorable risk factors regardless of submucosal invasion depth (>1000 μ m).45

According to the 2014 Japanese Society for Cancer of the Colon and Rectum, tumors with negative vertical margin but submucosal invasion depth ($\geq 1000 \ \mu m$), histological type of poorly differentiated adenocarcinoma, signet ring cell carcinoma, or mucinous carcinoma, grade 2–3 tumor budding (high grade) and positive vessel permeation are risk factors for lymph node metastasis<u>32</u> and may warrant additional surgical resection on a case-by-case basis. From the Western perspective, all of the above mentioned criteria, in addition to tumor location in the lower third of the rectum, may warrant additional resection.<u>40</u>

One of the less commonly used tools and more experimental methods of LN metastasis prediction in T1 and T2 colorectal cancer is microRNA testing of the tumor; 5 microRNAs MIR32, MIR181B, MIR193B, MIR195, and MIR411 are shown to be associated with higher risk of LN metastasis.<u>46</u>

It has been described that the higher the tumor–stroma ratio, the higher the likelihood of LN metastasis in breast cancer and later stages of colon cancer. However, it does not appear that the higher stroma tumor in early stages of cancer is linked to higher LN metastasis. Most recently in a multicenter case-cohort study of 261 patients with T1 colorectal cancer, compared with stroma-low T1 colorectal cancer tumors, stroma-high tumors were more often located in the rectum.<u>47</u> The invasion depth of stroma-high T1 colorectal cancers was also greater than that of stroma-low tumors (median depth 4.5 vs 4.0 mm).<u>47</u> Despite this observation, stroma-high tumors were not associated with LN metastasis or recurrence in T1 colon cancer lesions.<u>47</u> New Proposed Scoring for the Estimation of ESD Success

In 2020, Li et al proposed a novel scoring model for prediction of technically difficult ESD for large superficial colorectal tumors. Their proposed clinical score comprised the following: tumor size of 30 to 50 mm (1 point) or \geq 50 mm (2 points); \geq 2/3 circumference of the lesion (2 points); location in the cecum (1 point); flexure (2 points) or dentate line (1 point); and laterally spreading tumor non-granular lesions (1 point). The probabilities of successful ESD within 60 minutes were easy (score = 0), intermediate (score = 1), difficult (score \geq 4).48

<u>Go to:</u>

Technique and Device-Assisted ESD

Standard ESD involves the following steps: marking the margin of the resection with the tip of the knife, injection of a lifting solution into the submucosa to elevate the mucosa, circumferential incision around the lesion using an electrosurgical knife (ITKnife and ITKnife nano, hook knife, triangle tip knife, flex knife, hybrid knife) followed by submucosal dissection via submucosal water jet or serial injections followed by hemostasis as needed.<u>49 Figure 1</u> illustrates post ESD resection bed in the rectum.

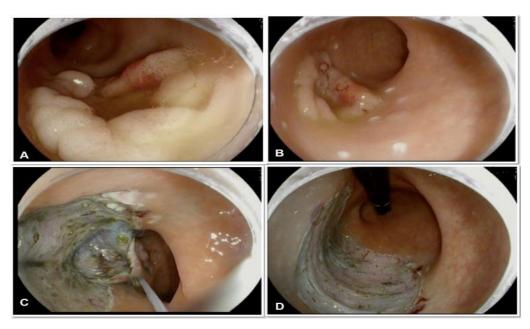

Figure 1

Steps of colonic ESD in the rectum using traction. (A) 4 cm rectal granular lateral spreading polyp with central depression but no evidence of invasive component. (B) The lesion marked with soft coagulation current. (C) Submucosal dissection with the help of snare traction. (D) Post-ESD resection bed.

Standard ESD is performed via an assisted cap to provide adequate visualization between the lesion and the endoscope.<u>50</u> The two main modifications of the standard ESD are tunneling ESD and the pocket-creation techniques. In the pocket-creation method, by utilizing a small-caliber-tip transparent hood a large submucosal pocket is created to facilitate dissection.<u>51,52</u> In tunneling ESD technique a submucosal tunnel is created towards the targeted lesion from an initial incision site some distance from the therapeutic target.<u>53</u> In comparison to the tunneling technique, initial minimal incision with submucosal pocket creation under the lesion provides better stability of the dissection plan.<u>54</u> Takezawa et al compared pocket methods with conventional ESD techniques in 887 colonic lesions.<u>54</u> En-bloc resection and R0 resection rates were significantly higher amongst colonic lesions resected with the pocket method than lesions resected with standard technique: en-bloc 100% vs 96% and R0 resection rate 91% vs 85%.<u>54</u> Although not commonly practiced, Stasinos et al showed successful curative R0 resection in 4 patients with large rectal lesions (7–18 cm) using a double-tunneling butterfly method, creating two tunnels that are transformed into bilateral flaps, leaving a submucosal septum between them.<u>55</u>

Traction of the lesion is a crucial step during ESD allowing for better visualization of the dissection plan and field of vision. Various devices and methods have been proposed over the years to improve efficacy and shorten the procedure time while performing colonic ESD. These methods include but are not limited to clip-with-line method,<u>56–58</u> double clips and rubber band technique,<u>59</u> multi-loop traction method,<u>60</u> S-O clip-assisted method,<u>58</u> dual scope method,<u>61</u> clip flap method,<u>62</u> and magnetic bead-assisted technique.<u>63</u> The mainstem of all these methods is lifting the mucosal flap with an attachment fitted to the endoscope in order to allow space for adequate dissection under and around the targeted lesion. Considering colonic mucosa is thinner than stomach mucosa and bowel has synchronized movement with breathing, utilizing an effective retraction method is highly important to achieve curative resection in the shortest time period.<u>64</u>

In order to improve colonic ESD practice and to shorten procedure time, multiple techniques have been improvised. The concept of hybrid ESD/EMR was then introduced, which entails partial circumferential submucosal dissection of the lesion followed by removal of the remaining one-third of the lesion via assistance of an EMR polypectomy snare.<u>65</u> Although hybrid ESD shortens procedure time, the reported en-

bloc resection is lower than standard ESD. The reported R0 resection rate in studies comparing cap-assisted ESD and hybrid ESD has been 73.6–93.5% and 19–96%, respectively.<u>66–73</u> The risk of major complications such as delayed bleeding and perforation, varied amongst published studies without an obvious trend; delayed bleeding was reported in up to 11% and 6% of standard ESDs and hybrid ESDs, respectively.<u>66–73</u> Perforation was reported in up to 16% of standard ESDs and 11% of hybrid ESDs.<u>66–73</u>

Most recently, the double balloon endoluminal intervention platform (DEIP) (Lumendi, United States) has been introduced. DEIP is an add-on assisted device loaded over the endoscope containing two manually inflatable balloons providing a more stabilized dissection plan. In order to stabilize the colon and facilitate the dissection process, a dynamic retraction is achieved via a suture attached to the proximal balloon anchoring and retracting the tip of the lesion via a clip.74 Ismail et al demonstrated the efficacy of DEIP and standard ESD in humans. In their study of 111 colorectal lesions, 60 were removed via DEIP and 51 via the standard ESD platform.74 The en-bloc resection rates in ESD and DEIP groups were 76.5% and 78.3%, respectively.74 There was no statistically significant difference in risk of major complications: micro perforation occurred in one patient in the DEIP group treated with a clip and abdominal pain was slightly higher in the DIEP group (5% vs 3.9%).74 Authors acknowledge that DEIP provides adequate stability without the need for creating a pocket, which could be challenging in certain locations such as lesions behind folds or in fibrotic lesions.74 However, this is a new platform and further studies are needed to establish the effectiveness of this novel device. Figure 2 illustrates traction with flexible grasper and DIEP for dissection during ESD.

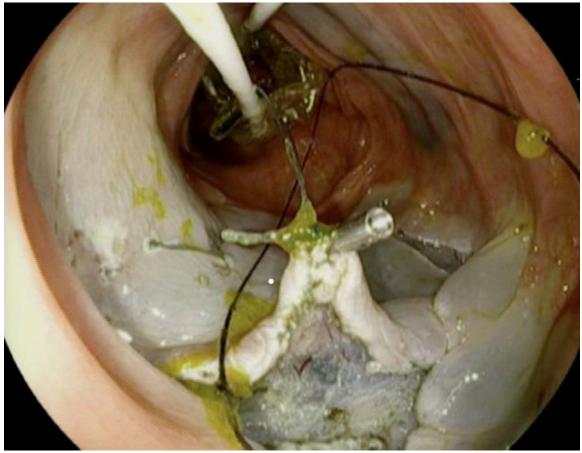

<u>Figure 2</u> Traction with flexible grasper and DIEP for traction during ESD.

Another method to facilitate ESD, especially in challenging situations such as large lesions, severe fibrosis, fatty infiltration or evidence of tattoo in the submucosal layer, is underwater ESD. Nagata described successful en-bloc resection of 24 colonic lesions up to 30 mm without any associated major complications such as perforation. <u>75</u> One advantage of this techniques is the "buoyancy effect" which means opening of the mucosal flap aided by subwater emergence. <u>75</u> Underwater ESD has been shown to be more effective in enbloc resection of larger lesions. <u>76</u> Hideaki et al also were able to demonstrate that saline-pocket ESD can be performed faster (20.1 vs 16.3 mm²/min) and lead to a shorter procedure time (29.5 vs 41 minutes) in comparison to standard ESD with gas insufflation.<u>77</u>

Post ESD Defect Closure

Defect closure may be achieved with placement of endoclips or endoscopic suturing. Defect closure with an endoscopic suturing device has shown reassuring results of 93–100% success rate in the literature. Before recent advances in utilizing endoscopic suturing devices, endoscopists applied a variety of techniques in order to facilitate large defect closure. Examples of such efforts include loop clip method using an endoloop snare,<u>78</u> a clipping method using the "8-ring",<u>79</u> "hold-and-drag" closure technique using repositionable clips,<u>80</u> and loop string-assisted clip suturing closure technique.<u>81</u> In addition, over-the-scope clip also had promising results in post-ESD closure; however, success rate decreased with an increase in the defect size (66% for >30mm vs 100% for defects <20mm).<u>82</u>

In terms of advances in the endoscopic suturing platform, Kantsevoy et al reported the outcome of 21 patients with iatrogenic colonic perforations (screening colon=2, balloon dilation=1, post EMR/ESD=18) from 2009 to 2014. The majority of defects were closed with endoscopic suturing (n=16) in comparison to 5 colonic perforations which were treated with hemostatic clips.<u>83</u> The success rate of endoscopic closure with OverStitch[™] was 100% in comparison to zero success rate in clip closure group.<u>83</u> A large case series in 2015 of OverStitch[™] endoscopic suturing in 22 ESD defects, 24 endoscopic full-thickness resection defects, and 16 accidental perforations was remarkable for 100% successful closure.<u>84</u> Very recently, Hammad et al reported successful defect closure in 31 patients who underwent ESD (58% gastric and 42% rectal) in a single-center prospective cohort study<u>85</u> utilizing OverStitch[™].

Comparison of Outcomes of ESD vs EMR vs Surgery

EMR and ESD have been the initial standard practice in approaching early-stage colorectal cancer in Western countries. Although EMR is faster and more feasible, it carries higher recurrence rates and less en-bloc and curative resection rates in comparison to ESD. Considering the complex nature of ESD, it is expected to carry a slightly higher complication profile compared to EMR. Multiple trials have compared the feasibility, success, and complication rates of EMR and ESD in the management of early stage colorectal lesions.

In a meta-analysis by Kohgo et al of 8 studies from 2005 and 2013 including 2299 colonic lesions, the pooled odds ratio of curative resection and recurrence for ESD versus EMR was 4.26 and 0.08, respectively.<u>86</u> At the same time, odds ratio of delayed bleeding by ESD versus EMR was 0.85; however, perforation rate was higher, carrying an odds ratio of 4.96 by ESD versus EMR.<u>86</u> Zhao et al, in a recent meta-analysis of 12 published studies performed in China, Japan and South Korea from 2010 to 2014, evaluated 3062 lesions (EMR: 1906; ESD: 1156).<u>87</u> The en-bloc resection and complete resection rates of ESD and EMR were 95% and 93.2% versus 42.8% and 71.9%, respectively.<u>87</u> Bleeding rate was reported to be similar in this study (4.2% vs 3.5%).<u>87</u> Perforation rates of EMR and ESD were 1.8% and 2.4%, respectively, which displayed a significant difference.<u>87</u> The recurrence rate of EMR was significantly higher than that of ESD (15.9% vs 0.5%).<u>87</u> In a retrospective case-controlled study of 373 colorectal tumors \geq 20 mm in Japan, 145 were treated with ESD and 228 were treated with EMR.<u>88</u> The recurrence rate after ESD and EMR was 2% and 14%, respectively.<u>88</u> Perforation rate was 6.2% in the ESD group vs 1.3% in the EMR group, while delayed bleeding rate was 1.4% in the ESD group versus 3.1% in the EMR group.<u>88</u>

A population-based study of 13,157 patients conducted in the United States reported no difference in the 5year survival rate between endoscopic resection and surgical treatment for early stage colon cancers located in the left colon regardless of size and right-sided lesions that were <2 cm; however, surgical resection had greater survival in comparison to endoscopic resection (20–39 mm: 91.8 vs 74.2%; \geq 40 mm: 92.4 vs 60%).89 Similarly, Mounzer et al also reported no difference in 5-year colorectal cancer-specific recurrence-free survival rates (97.6% vs 97.5%; p=0.75) between endoscopic resection and surgical resection of T1 colorectal tumors.90

Local Recurrence After ESD

There is a growing number of published literature focusing on long-term efficacy and recurrence rate after ESD. In one of the original studies, by Yamada et al, five-year cumulative overall cancer recurrence rate was 1.6% in 423 colonic dysplastic and neoplastic lesions.91 Overall, local recurrence after ESD is up to 2% in the literature.5 Risk factors for higher recurrence incidence in the published literature are location in the rectum, lesions of \geq 50 mm in diameter, piecemeal resection, trimming after resection, and positive horizontal margin.92 Although it is recommended that patients with unfavorable features proceed with additional treatment, in a recent study of 29 patients with rectal T1 cancer who underwent local resection (ESD = 17) in Japan, 12 patients elected not to proceed with additional treatment. Eight out of 12 patients had only deep mucosal invasion (>1000 µm), others had more than one risk factor, and risk of local recurrence in 3 years was zero.93

In a systemic review by Fuccio et al, R0 resection and en-bloc resection rates were significantly higher in Asian countries versus non-Asian countries: 85.6% vs 71.3% and 93% vs 81.2%, respectively.94 The overall rate of delayed bleeding and perforation in this review, which included 94 studies, was 2.7% and 5.2%. However, the rate of complication was higher in non-Asian countries in comparison to Asian countries (delayed bleeding: 4.2% vs 2.4%; perforation: 8.6% vs 4.5%).94 The overall recurrence rate was 1.7% in 24 months; 3.4% in non-Asian studies versus 1.3% in Asian studies.94 However, most recently Draganov et al published the results of their large prospective study of 692 patients who underwent ESD in North America.95 According to their results, R0 and en-bloc resection rates were 84.5% and 91.5%, respectively, which is higher than previous published rates in non-Asian countries, that is, 2.3% bleeding and 2.9% perforation rates.95 These results coincide more with the success rates seen in Asian studies, which could be due to improved expertise in the non-Asian countries.

In a single-center, US-based study at Cleveland Clinic from 2000 to 2016, of 254 large colonic polyps (\geq 20 mm) with high-grade dysplasia, 138 had piecemeal resection and 116 underwent en-bloc resection. Local recurrence was diagnosed in 6 cases in the entire cohort in patients with original piecemeal resection (HR 11.4; 0.48–273).96 The result of this study highlights the fact that, although malignancy recurrence after piecemeal endoscopic resection is uncommon, it is of significant clinical importance and ESD provides favorable long-term outcome in comparison to piecemeal resection.

References:

- Cao Y, Liao C, Tan A, Gao Y, Mo Z, Gao F. Meta-analysis of endoscopic submucosal dissection versus endoscopic mucosal resection for tumors of the gastrointestinal tract. Endoscopy. 2009;41(9):751–757. doi: 10.1055/s-0029-1215053 [PubMed] [CrossRef] [Google Scholar]
- Fukuzawa M, Gotoda T. History of endoscopic submucosal dissection and role for colorectal endoscopic submucosal dissection: a Japanese perspective. Gastrointest Interv. 2012;1(1):30–35. doi: 10.1016/j.gii.2012.09.001 [CrossRef] [Google Scholar]
- Pimentel-Nunes P, Dinis-Ribeiro M, Ponchon T, et al. Endoscopic submucosal dissection: European Society of Gastrointestinal Endoscopy (ESGE) Guideline. Endoscopy. 2015;47(9):829–854. doi: 10.1055/s-0034-1392882 [PubMed] [CrossRef] [Google Scholar]
- 4. Tanaka S, Kashida H, Saito Y, et al. JGES guidelines for colorectal endoscopic submucosal dissection/endoscopic mucosal resection. Dig Endosc. 2015;27(4):417–434. doi: 10.1111/den.12456 [PubMed] [CrossRef] [Google Scholar]
- Draganov PV, Wang AY, Othman MO, Fukami N. AGA institute clinical practice update: endoscopic submucosal dissection in the United States. Clin Gastroenterol Hepatol. 2019;17(1):16–25.e11. doi: 10.1016/j.cgh.2018.07.041 [PubMed] [CrossRef] [Google Scholar]

- 6. Park CH, Yang DH, Kim JW, et al. Clinical practice guideline for endoscopic resection of early gastrointestinal cancer. Intest Res. 2020;53(2):142. [PMC free article] [PubMed] [Google Scholar]
- Lambert R. The Paris endoscopic classification of superficial neoplastic lesions: esophagus, stomach, and colon: november 30 to december 1, 2002. Gastrointest Endosc. 2003;58(6):S3–S43. doi: 10.1016/S0016-5107(03)02159-X [PubMed] [CrossRef] [Google Scholar]
- 8. Milosavljevic T, Popovic D, Zec S, Krstic M, Mijac D. Accuracy and pitfalls in the assessment of early gastrointestinal lesions. Dig Dis. 2019;37(5):364–373. doi: 10.1159/000495849 [PubMed] [CrossRef] [Google Scholar]
- Moss A, Bourke MJ, Williams SJ, et al. Endoscopic mucosal resection outcomes and prediction of submucosal cancer from advanced colonic mucosal neoplasia. Gastroenterology. 2011;140(7):1909–1918. doi: 10.1053/j.gastro.2011.02.062 [PubMed] [CrossRef] [Google Scholar]
- Uraoka T, Saito Y, Matsuda T, et al. Endoscopic indications for endoscopic mucosal resection of laterally spreading tumours in the colorectum. Gut. 2006;55(11):1592–1597. doi: 10.1136/gut.2005.087452 [PMC free article] [PubMed] [CrossRef] [Google Scholar]
- 11. Xu MD, Wang XY, Li QL, et al. Colorectal lateral spreading tumor subtypes: clinicopathology and outcome of endoscopic submucosal dissection. Int J Colorectal Dis. 2013;28(1):63–72. doi: 10.1007/s00384-012-1543-2 [PubMed] [CrossRef] [Google Scholar]
- 12. Bogie RMM, Veldman MHJ, Snijders L, et al. Endoscopic subtypes of colorectal laterally spreading tumors (LSTs) and the risk of submucosal invasion: a meta-analysis. Endoscopy. 2018;50(3):263–282. doi: 10.1055/s-0043-121144 [PubMed] [CrossRef] [Google Scholar]
- Kudo S, Tamura S, Nakajima T, Yamano H, Kusaka H, Watanabe H. Diagnosis of colorectal tumorous lesions by magnifying endoscopy. Gastrointest Endosc. 1996;44(1):8–14. doi: 10.1016/S0016-5107(96)70222-5 [PubMed] [CrossRef] [Google Scholar]
- 14. Li M, Ali SM, Umm-a-OmarahGilani S, Liu J, Li YQ, Zuo XL. Kudo's pit pattern classification for colorectal neoplasms: a meta-analysis. World J Gastroenterol. 2014;20(35):12649–12656. doi: 10.3748/wjg.v20.i35.12649 [PMC free article] [PubMed] [CrossRef] [Google Scholar]
- 15. Hayashi N, Tanaka S, Hewett DG, et al. Endoscopic prediction of deep submucosal invasive carcinoma: validation of the narrow-band imaging international colorectal endoscopic (NICE) classification. Gastrointest Endosc. 2013;78(4):625–632. doi: 10.1016/j.gie.2013.04.185 [PubMed] [CrossRef] [Google Scholar]
- 16. Sano Y, Tanaka S, Kudo SE, et al. Narrow-band imaging (NBI) magnifying endoscopic classification of colorectal tumors proposed by the Japan NBI expert team. Dig Endosc. 2016;28(5):526–533. doi: 10.1111/den.12644 [PubMed] [CrossRef] [Google Scholar]
- 17. Iwatate M, Sano Y, Tanaka S, et al. Validation study for development of the Japan NBI expert team classification of colorectal lesions. Dig Endosc. 2018;30(5):642–651. doi: 10.1111/den.13065 [PubMed] [CrossRef] [Google Scholar]
- 18. Wang Y, Li WK, Wang YD, Liu KL, Wu J. Diagnostic performance of narrow-band imaging international colorectal endoscopic and Japanese narrow-band imaging expert team classification systems for colorectal cancer and precancerous lesions. World J Gastrointest Oncol. 2021;13(1):58–68. doi: 10.4251/wjgo.v13.i1.58 [PMC free article] [PubMed] [CrossRef] [Google Scholar]
- 19. Nakano A, Hirooka Y, Yamamura T, et al. Comparison of the diagnostic ability of blue laser imaging magnification versus pit pattern analysis for colorectal polyps. Endosc Int Open. 2017;5(4):E224–E231. doi: 10.1055/s-0043-102400 [PMC free article] [PubMed] [CrossRef] [Google Scholar]
- 20. Min M, Deng P, Zhang W, Sun X, Liu Y, Nong B. Comparison of linked color imaging and white-light colonoscopy for detection of colorectal polyps: a multicenter, randomized, crossover trial. Gastrointest Endosc. 2017;86(4):724–730. doi: 10.1016/j.gie.2017.02.035 [PubMed] [CrossRef] [Google Scholar]
- 21. Paggi S, Mogavero G, Amato A, et al. Linked color imaging reduces the miss rate of neoplastic lesions in the right colon: a randomized tandem colonoscopy study. Endoscopy. 2018;50(4):396–402. doi: 10.1055/a-0580-7405 [PubMed] [CrossRef] [Google Scholar]
- 22. Kodashima S, Fujishiro M. Novel image-enhanced endoscopy with i-scan technology. World J Gastroenterol. 2010;16(9):1043–1049. doi: 10.3748/wjg.v16.i9.1043 [PMC free article] [PubMed] [CrossRef] [Google Scholar]
- Lee JS, Jeon SW, Kwon YH. Comparative study of narrow-band imaging and i-scan for predicting the histology of intermediate-to-large colorectal polyps: a prospective, randomized pilot study. Clin Endosc. 2021. doi: 10.5946/ce.2020.257.Online ahead of print. [PMC free article] [PubMed] [CrossRef] [Google Scholar]
- 24. Amin MB, Edge SB. AJCC Cancer Staging Manual. Springer; 2017. [PubMed] [Google Scholar]
- Haggitt RC, Glotzbach RE, Soffer EE, Wruble LD. Prognostic factors in colorectal carcinomas arising in adenomas: implications for lesions removed by endoscopic polypectomy. Gastroenterology. 1985;89(2):328–336. doi: 10.1016/0016-5085(85)90333-6 [PubMed] [CrossRef] [Google Scholar]
- Kikuchi R, Takano M, Takagi K, et al. Management of early invasive colorectal cancer. Risk of recurrence and clinical guidelines. Dis Colon Rectum. 1995;38(12):1286–1295. doi: 10.1007/BF02049154 [PubMed] [CrossRef] [Google Scholar]
- Puli SR, Bechtold ML, Reddy JB, Choudhary A, Antillon MR, Brugge WR. How good is endoscopic ultrasound in differentiating various T stages of rectal cancer? Meta-analysis and systematic review. Ann Surg Oncol. 2009;16(2):254–265. doi: 10.1245/s10434-008-0231-5 [PubMed] [CrossRef] [Google Scholar]

- Ashraf S, Hompes R, Slater A, et al. A critical appraisal of endorectal ultrasound and transanal endoscopic microsurgery and decision-making in early rectal cancer. Colorectal Dis. 2012;14(7):821–826. doi: 10.1111/j.1463-1318.2011.02830.x [PubMed] [CrossRef] [Google Scholar]
- 29. Kongkam P, Linlawan S, Aniwan S, et al. Forward-viewing radial-array echoendoscope for staging of colon cancer beyond the rectum. World J Gastroenterol. 2014;20(10):2681–2687. doi: 10.3748/wjg.v20.i10.2681 [PMC free article] [PubMed] [CrossRef] [Google Scholar]
- 30. Gall TM, Markar SR, Jackson D, Haji A, Faiz O. Mini-probe ultrasonography for the staging of colon cancer: a systematic review and meta-analysis. Colorectal Dis. 2014;16(1):01–08. doi: 10.1111/codi.12445 [PubMed] [CrossRef] [Google Scholar]
- 31. Castro-Pocas FM, Dinis-Ribeiro M, Rocha A, Santos M, Araújo T, Pedroto I. Colon carcinoma staging by endoscopic ultrasonography miniprobes. Endosc Ultrasound. 2017;6(4):245–251. doi: 10.4103/2303-9027.190921 [PMC free article] [PubMed] [CrossRef] [Google Scholar]
- 32. Saitoh Y, Inaba Y, Sasaki T, Sugiyama R, Sukegawa R, Fujiya M. Management of colorectal T1 carcinoma treated by endoscopic resection. Dig Endosc. 2016;28(3):324–329. doi: 10.1111/den.12503 [PubMed] [CrossRef] [Google Scholar]
- 33. Nascimbeni R, Burgart LJ, Nivatvongs S, Larson DR. Risk of lymph node metastasis in T1 carcinoma of the colon and rectum. Dis Colon Rectum. 2002;45(2):200–206. doi: 10.1007/s10350-004-6147-7 [PubMed] [CrossRef] [Google Scholar]
- 34. Beaton C, Twine CP, Williams GL, Radcliffe AG. Systematic review and meta-analysis of histopathological factors influencing the risk of lymph node metastasis in early colorectal cancer. Colorectal Dis. 2013;15(7):788–797. doi: 10.1111/codi.12129 [PubMed] [CrossRef] [Google Scholar]
- 35. Choi JY, Jung SA, Shim KN, et al. Meta-analysis of predictive clinicopathologic factors for lymph node metastasis in patients with early colorectal carcinoma. J Korean Med Sci. 2015;30(4):398–406. doi: 10.3346/jkms.2015.30.4.398 [PMC free article] [PubMed] [CrossRef] [Google Scholar]
- 36. Kitajima K, Fujimori T, Fujii S, et al. Correlations between lymph node metastasis and depth of submucosal invasion in submucosal invasive colorectal carcinoma: a Japanese collaborative study. J Gastroenterol. 2004;39(6):534–543. doi: 10.1007/s00535-004-1339-4 [PubMed] [CrossRef] [Google Scholar]
- 37. Zeng C, Xiong D, Cheng F, et al. Retrospective analysis of LNM risk factors and the effect of chemotherapy in early colorectal cancer: a Chinese multicenter study. BMC Cancer. 2020;20(1):1067. doi: 10.1186/s12885-020-07363-6 [PMC free article] [PubMed] [CrossRef] [Google Scholar]
- 38. Lee SH, Cho HD, Park DI, et al. Pathological predictors for defining a therapeutic strategy for early colon cancer after endoscopic resection: multicenter retrospective analysis from surgically resected specimens. Hepatogastroenterology. 2014;61(131):642–646. [PubMed] [Google Scholar]
- 39. Han J, Hur H, Min BS, Lee KY, Kim NK. Predictive factors for lymph node metastasis in submucosal invasive colorectal carcinoma: a new proposal of depth of invasion for radical surgery. World J Surg. 2018;42(8):2635–2641. doi: 10.1007/s00268-018-4482-4 [PubMed] [CrossRef] [Google Scholar]
- 40. Bartel MJ, Brahmbhatt BS, Wallace MB. Management of colorectal T1 carcinoma treated by endoscopic resection from the Western perspective. Dig Endosc. 2016;28(3):330–341. doi: 10.1111/den.12598 [PubMed] [CrossRef] [Google Scholar]
- Bosch SL, Teerenstra S, de Wilt JH, Cunningham C, Nagtegaal ID. Predicting lymph node metastasis in pT1 colorectal cancer: a systematic review of risk factors providing rationale for therapy decisions. Endoscopy. 2013;45(10):827– 834. doi: 10.1055/s-0033-1344238 [PubMed] [CrossRef] [Google Scholar]
- 42. D'Amico F, Amato A, Iannone A, et al. Risk of covert submucosal cancer in patients with granular mixed laterally spreading tumors. Clin Gastroenterol Hepatol. 2020;19(7):1395–1401. [PubMed] [Google Scholar]
- 43. Okabe S, Shia J, Nash G, et al. Lymph node metastasis in T1 adenocarcinoma of the colon and rectum. J Gastrointest Surg. 2004;8(8):1032–1039; discussion 1039–1040. doi: 10.1016/j.gassur.2004.09.038 [PubMed] [CrossRef] [Google Scholar]
- Nakadoi K, Tanaka S, Kanao H, et al. Management of T1 colorectal carcinoma with special reference to criteria for curative endoscopic resection. J Gastroenterol Hepatol. 2012;27(6):1057–1062. doi: 10.1111/j.1440-1746.2011.07041.x [PubMed] [CrossRef] [Google Scholar]
- 45. Yoshii S, Nojima M, Nosho K, et al. Factors associated with risk for colorectal cancer recurrence after endoscopic resection of T1 tumors. Clin Gastroenterol Hepatol. 2014;12(2):292–302.e293. doi: 10.1016/j.cgh.2013.08.008 [PubMed] [CrossRef] [Google Scholar]
- 46. Ozawa T, Kandimalla R, Gao F, et al. A microRNA signature associated with metastasis of T1 colorectal cancers to lymph nodes. Gastroenterology. 2018;154(4):844–848.e847. doi: 10.1053/j.gastro.2017.11.275 [PMC free article] [PubMed] [CrossRef] [Google Scholar]
- 47. Dang H, van Pelt GW, Haasnoot KJ, et al. Tumour-stroma ratio has poor prognostic value in non-pedunculated T1 colorectal cancer: a multi-centre case-cohort study. United Eur Gastroenterol J. 2020;9(4):478–485. [PMC free article] [PubMed] [Google Scholar]

- 48. Li B, Shi Q, Xu EP, et al. Prediction of technically difficult endoscopic submucosal dissection for large superficial colorectal tumors: a novel clinical score model. Gastrointest Endosc. 2021;94(1):133–144.e3. doi:10.1016/j.gie.2020.11.012 [PubMed] [Google Scholar]
- 49. Harlow C, Sivananthan A, Ayaru L, Patel K, Darzi A, Patel N. Endoscopic submucosal dissection: an update on tools and accessories. Ther Adv Gastrointest Endosc. 2020;13:2631774520957220. [PMC free article] [PubMed] [Google Scholar]
- 50. Draganov PV, Gotoda T, Chavalitdhamrong D, Wallace MB. Techniques of endoscopic submucosal dissection: application for the Western endoscopist? Gastrointest Endosc. 2013;78(5):677–688. doi: 10.1016/j.gie.2013.07.033 [PubMed] [CrossRef] [Google Scholar]
- 51. Hayashi Y, Miura Y, Yamamoto H. Pocket-creation method for the safe, reliable, and efficient endoscopic submucosal dissection of colorectal lateral spreading tumors. Dig Endosc. 2015;27(4):534–535. doi: 10.1111/den.12465 [PubMed] [CrossRef] [Google Scholar]
- 52. Hayashi Y, Sunada K, Takahashi H, et al. Pocket-creation method of endoscopic submucosal dissection to achieve en bloc resection of giant colorectal subpedunculated neoplastic lesions. Endoscopy. 2014;46(Suppl 1 UCTN):E421– 422. doi: 10.1055/s-0034-1377438 [PubMed] [CrossRef] [Google Scholar]
- 53. Xu MD, Cai MY, Zhou PH, et al. Submucosal tunneling endoscopic resection: a new technique for treating upper GI submucosal tumors originating from the muscularis propria layer (with videos). Gastrointest Endosc. 2012;75(1):195–199. doi: 10.1016/j.gie.2011.08.018 [PubMed] [CrossRef] [Google Scholar]
- 54. Takezawa T, Hayashi Y, Shinozaki S, et al. The pocket-creation method facilitates colonic endoscopic submucosal dissection (with video). Gastrointest Endosc. 2019;89(5):1045–1053. doi: 10.1016/j.gie.2019.01.022 [PubMed] [CrossRef] [Google Scholar]
- 55. Stasinos I, Toyonaga T, Suzuki N. Double-tunneling butterfly method for endoscopic submucosal dissection of extensive rectal neoplasms. VideoGIE. 2020;5(2):80–85. doi: 10.1016/j.vgie.2019.11.003 [PMC free article] [PubMed] [CrossRef] [Google Scholar]
- 56. Oyama T. Counter traction makes endoscopic submucosal dissection easier. Clin Endosc. 2012;45(4):375–378. doi: 10.5946/ce.2012.45.4.375 [PMC free article] [PubMed] [CrossRef] [Google Scholar]
- 57. Okamoto K, Muguruma N, Kitamura S, Kimura T, Takayama T. Endoscopic submucosal dissection for large colorectal tumors using a cross-counter technique and a novel large-diameter balloon overtube. Dig Endosc. 2012;24(Suppl 1):96–99. doi: 10.1111/j.1443-1661.2012.01264.x [PubMed] [CrossRef] [Google Scholar]
- 58. Ritsuno H, Sakamoto N, Osada T, et al. Prospective clinical trial of traction device-assisted endoscopic submucosal dissection of large superficial colorectal tumors using the S-O clip. Surg Endosc. 2014;28(11):3143–3149. doi: 10.1007/s00464-014-3572-0 [PubMed] [CrossRef] [Google Scholar]
- 59. Oung B, Rivory J, Chabrun E, et al. ESD with double clips and rubber band traction of neoplastic lesions developed in the appendiceal orifice is effective and safe. Endosc Int Open. 2020;8(3):E388–E395. doi: 10.1055/a-1072-4830 [PMC free article] [PubMed] [CrossRef] [Google Scholar]
- 60. Suzuki Y, Tanuma T, Nojima M, et al. Multiloop as a novel traction method in accelerating colorectal endoscopic submucosal dissection. Gastrointest Endosc. 2020;91(1):185–190. doi: 10.1016/j.gie.2019.08.042 [PubMed] [CrossRef] [Google Scholar]
- 61. Uraoka T, Ishikawa S, Kato J, et al. Advantages of using thin endoscope-assisted endoscopic submucosal dissection technique for large colorectal tumors. Dig Endosc. 2010;22(3):186–191. doi: 10.1111/j.1443-1661.2010.00992.x [PubMed] [CrossRef] [Google Scholar]
- 62. Yamamoto K, Hayashi S, Nakabori T, Shibuya M, Ichiba M, Inada M. Endoscopic submucosal dissection using endoclips to assist in mucosal flap formation (novel technique: "clip flap method"). Endoscopy. 2012;44(Suppl 2 UCTN):E334–E335. doi: 10.1055/s-0032-1309860 [PubMed] [CrossRef] [Google Scholar]
- 63. Ye L, Yuan X, Pang M, et al. Magnetic bead-assisted endoscopic submucosal dissection: a gravity-based traction method for treating large superficial colorectal tumors. Surg Endosc. 2019;33(6):2034–2041. doi: 10.1007/s00464-019-06799-7 [PMC free article] [PubMed] [CrossRef] [Google Scholar]
- 64. Wang F, Leng X, Gao Y, et al. Endoscopic submucosal dissection of distal intestinal tumors using grasping forceps for traction. Tech Coloproctol. 2019;23(11):1079–1083. doi: 10.1007/s10151-019-02102-x [PubMed] [CrossRef] [Google Scholar]
- 65. Okamoto K, Muguruma N, Kagemoto K, et al. Efficacy of hybrid endoscopic submucosal dissection (ESD) as a rescue treatment in difficult colorectal ESD cases. Dig Endosc. 2017;29(Suppl 2):45–52. doi: 10.1111/den.12863 [PubMed] [CrossRef] [Google Scholar]
- 66. Bae JH, Yang DH, Lee S, et al. Optimized hybrid endoscopic submucosal dissection for colorectal tumors: a randomized controlled trial. Gastrointest Endosc. 2016;83(3):584–592. doi: 10.1016/j.gie.2015.06.057 [PubMed] [CrossRef] [Google Scholar]
- 67. Białek A, Pertkiewicz J, Karpińska K, Marlicz W, Bielicki D, Starzyńska T. Treatment of large colorectal neoplasms by endoscopic submucosal dissection: a European single-center study. Eur J Gastroenterol Hepatol. 2014;26(6):607– 615. doi: 10.1097/MEG.00000000000079 [PubMed] [CrossRef] [Google Scholar]

- Byeon JS, Yang DH, Kim KJ, et al. Endoscopic submucosal dissection with or without snaring for colorectal neoplasms. Gastrointest Endosc. 2011;74(5):1075–1083. doi: 10.1016/j.gie.2011.03.1248 [PubMed] [CrossRef] [Google Scholar]
- 69. Kim YJ, Kim ES, Cho KB, et al. Comparison of clinical outcomes among different endoscopic resection methods for treating colorectal neoplasia. Dig Dis Sci. 2013;58(6):1727–1736. doi: 10.1007/s10620-013-2560-x [PubMed] [CrossRef] [Google Scholar]
- 70. Lee EJ, Lee JB, Lee SH, Youk EG. Endoscopic treatment of large colorectal tumors: comparison of endoscopic mucosal resection, endoscopic mucosal resection-precutting, and endoscopic submucosal dissection. Surg Endosc. 2012;26(8):2220–2230. doi: 10.1007/s00464-012-2164-0 [PubMed] [CrossRef] [Google Scholar]
- 71. Rahmi G, Hotayt B, Chaussade S, et al. Endoscopic submucosal dissection for superficial rectal tumors: prospective evaluation in France. Endoscopy. 2014;46(8):670–676. doi: 10.1055/s-0034-1365810 [PubMed] [CrossRef] [Google Scholar]
- 72. Terasaki M, Tanaka S, Oka S, et al. Clinical outcomes of endoscopic submucosal dissection and endoscopic mucosal resection for laterally spreading tumors larger than 20 mm. J Gastroenterol Hepatol. 2012;27(4):734–740. doi: 10.1111/j.1440-1746.2011.06977.x [PubMed] [CrossRef] [Google Scholar]
- Toyonaga T, Man-i M, Fujita T, et al. Retrospective study of technical aspects and complications of endoscopic submucosal dissection for laterally spreading tumors of the colorectum. Endoscopy. 2010;42(9):714–722. doi: 10.1055/s-0030-1255654 [PubMed] [CrossRef] [Google Scholar]
- 74. Ismail MS, Bahdi F, Mercado MO, et al. ESD with double-balloon endoluminal intervention platform versus standard ESD for management of colon polyps. Endosc Int Open. 2020;8(10):E1273–E1279. doi: 10.1055/a-1226-6372 [PMC free article] [PubMed] [CrossRef] [Google Scholar]
- 75. Nagata M. Usefulness of underwater endoscopic submucosal dissection in saline solution with a monopolar knife for colorectal tumors (with videos). Gastrointest Endosc. 2018;87(5):1345–1353. doi: 10.1016/j.gie.2017.11.032 [PubMed] [CrossRef] [Google Scholar]
- 76. Ramos-Zabala F, García-Mayor M, Domínguez-Pino A, Alzina-Pérez A, Moreno-Almazán L. Combination of immersion in saline solution, pocket-creation method, water-jet hydrodissection, and hybrid knife "probe mode" simplifies endoscopic submucosal dissection in giant rectal polyp. VideoGIE. 2019;4(10):478–480. doi: 10.1016/j.vgie.2019.05.009 [PMC free article] [PubMed] [CrossRef] [Google Scholar]
- 77. Harada H, Nakahara R, Murakami D, et al. Saline-pocket endoscopic submucosal dissection for superficial colorectal neoplasms: a randomized controlled trial (with video). Gastrointest Endosc. 2019;90(2):278–287. doi: 10.1016/j.gie.2019.03.023 [PubMed] [CrossRef] [Google Scholar]
- 78. Sakamoto N, Beppu K, Matsumoto K, et al. "Loop Clip", a new closure device for large mucosal defects after EMR and ESD. Endoscopy. 2008;40(Suppl 2):E97–E98. doi: 10.1055/s-2007-995604 [PubMed] [CrossRef] [Google Scholar]
- 79. Fujii T, Ono A, Fu KI. A novel endoscopic suturing technique using a specially designed so-called "8-ring" in combination with resolution clips (with videos). Gastrointest Endosc. 2007;66(6):1215–1220. doi: 10.1016/j.gie.2007.05.054 [PubMed] [CrossRef] [Google Scholar]
- 80. Akimoto T, Goto O, Sasaki M, et al. "Hold-and-drag" closure technique using repositionable clips for large mucosal defects after colonic endoscopic submucosal dissection. Endosc Int Open. 2016;4(10):E1068–E1072. doi: 10.1055/s-0042-112126 [PMC free article] [PubMed] [CrossRef] [Google Scholar]
- 81. Hu X, Xu QW, Liu WH. Endoscopic loop string-assisted clip suturing closure of large mucosal defects after endoscopic submucosal dissection in the sigmoid colon. Am J Gastroenterol. 2020;115(1):15. doi: 10.14309/ajg.00000000000505 [PubMed] [CrossRef] [Google Scholar]
- Nishiyama N, Mori H, Kobara H, et al. Efficacy and safety of over-the-scope clip: including complications after endoscopic submucosal dissection. World J Gastroenterol. 2013;19(18):2752–2760. doi: 10.3748/wjg.v19.i18.2752 [PMC free article] [PubMed] [CrossRef] [Google Scholar]
- 83. Kantsevoy SV, Bitner M, Hajiyeva G, et al. Endoscopic management of colonic perforations: clips versus suturing closure (with videos). Gastrointest Endosc. 2016;84(3):487–493. doi: 10.1016/j.gie.2015.08.074 [PubMed] [CrossRef] [Google Scholar]
- 84. Stavropoulos SN, Modayil R, Friedel D. Current applications of endoscopic suturing. World J Gastrointest Endosc. 2015;7(8):777–789. doi: 10.4253/wjge.v7.i8.777 [PMC free article] [PubMed] [CrossRef] [Google Scholar]
- 85. Han S, Wani S, Edmundowicz SA, Soetikno R, Hammad H. Feasibility of endoscopic suturing to prevent adverse events and hospitalization after endoscopic submucosal dissection. Endosc Int Open. 2020;8(9):E1212–E1217. doi: 10.1055/a-1197-6534 [PMC free article] [PubMed] [CrossRef] [Google Scholar]
- 86. Fujiya M, Tanaka K, Dokoshi T, et al. Efficacy and adverse events of EMR and endoscopic submucosal dissection for the treatment of colon neoplasms: a meta-analysis of studies comparing EMR and endoscopic submucosal dissection. Gastrointest Endosc. 2015;81(3):583–595. doi: 10.1016/j.gie.2014.07.034 [PubMed] [CrossRef] [Google Scholar]
- Zhao H, Yin J, Ji C, Wang X, Wang N. Endoscopic mucosal resection versus endoscopic submucosal dissection for colorectal laterally spreading tumors: a meta-analysis. Rev Esp Enferm Dig. 2020. doi: 10.17235/reed.2020.6681/2019 [PubMed] [CrossRef] [Google Scholar]

- Saito Y, Fukuzawa M, Matsuda T, et al. Clinical outcome of endoscopic submucosal dissection versus endoscopic mucosal resection of large colorectal tumors as determined by curative resection. Surg Endosc. 2010;24(2):343– 352. doi: 10.1007/s00464-009-0562-8 [PubMed] [CrossRef] [Google Scholar]
- 89. Gangireddy VGR, Coleman T, Kanneganti P, et al. Polypectomy versus surgery in early colon cancer: size and location of colon cancer affect long-term survival. Int J Colorectal Dis. 2018;33(10):1349–1357. doi: 10.1007/s00384-018-3101-z [PubMed] [CrossRef] [Google Scholar]
- 90. Mounzer R, Das A, Yen RD, et al. Endoscopic and surgical treatment of malignant colorectal polyps: a populationbased comparative study. Gastrointest Endosc. 2015;81(3):733–740.e732. doi: 10.1016/j.gie.2014.11.049 [PubMed] [CrossRef] [Google Scholar]
- 91. Yamada M, Saito Y, Takamaru H, et al. Long-term clinical outcomes of endoscopic submucosal dissection for colorectal neoplasms in 423 cases: a retrospective study. Endoscopy. 2017;49(3):233–242. doi: 10.1055/s-0042-124366 [PubMed] [CrossRef] [Google Scholar]
- 92. Oka S, Tanaka S, Saito Y, et al. Local recurrence after endoscopic resection for large colorectal neoplasia: a multicenter prospective study in Japan. Am J Gastroenterol. 2015;110(5):697–707. doi: 10.1038/ajg.2015.96 [PubMed] [CrossRef] [Google Scholar]
- 93. Nishizaki D, Hoshino N, Hida K, et al. Nonsurgical management following local resection for early rectal cancer in patients with high-risk factors: a single-institute experience. J Anus Rectum Colon. 2020;4(4):174–180. doi: 10.23922/jarc.2020-019 [PMC free article] [PubMed] [CrossRef] [Google Scholar]
- 94. Fuccio L, Hassan C, Ponchon T, et al. Clinical outcomes after endoscopic submucosal dissection for colorectal neoplasia: a systematic review and meta-analysis. Gastrointest Endosc. 2017;86(1):74–86.e17. doi: 10.1016/j.gie.2017.02.024 [PubMed] [CrossRef] [Google Scholar]
- 95. Draganov PV, Aihara H, Karasik MS, et al. Endoscopic Submucosal Dissection (ESD) in North America: a large prospective multicenter study. Gastroenterology. 2021;160:2317–2327.e2. doi: 10.1053/j.gastro.2021.02.036 [PMC free article] [PubMed] [CrossRef] [Google Scholar]
- 96. Mehta N, Abushahin A, Sadaps M, et al. Recurrence with malignancy after endoscopic resection of large colon polyps with high-grade dysplasia: incidence and risk factors. Surg Endosc. 2020;35:2500–2508. [PubMed] [Google Scholar]